

CARDIOGENIC SHOCK DUE TO VENTRICULAR SEPTAL DEFECT (VSD) AFTER MYOCARDIAL INFARCTION

Albuquerque, José Diogo ^{*1}, Caldeira, Alexandre ¹, Coelho, Marta ¹, Côrte-Real, Hugo ²,

¹ Centro Hospitalar Universitário de Lisboa Norte, Serviço de Anestesiologia

² Centro Hospitalar Universitário de Lisboa Norte, Serviço de Cirurgia Cardio-Torácica – Unidade de Cuidados Intensivos

* Corresponding author: jdiogo.de.albuquerque@gmail.com

62 year-old man admitted in ICU post myocardial infarction with ventricular septal defect (VSD) and cardiogenic shock due to anterior descending artery stenosis. VSD corrected percutaneously after intra-aortic

balloon pump insertion, resulting in iatrogenic tricuspid regurgitation. Tricuspid valvuloplasty, VSD correction and CABG performed after patient stabilization. Discharge after 26 days.

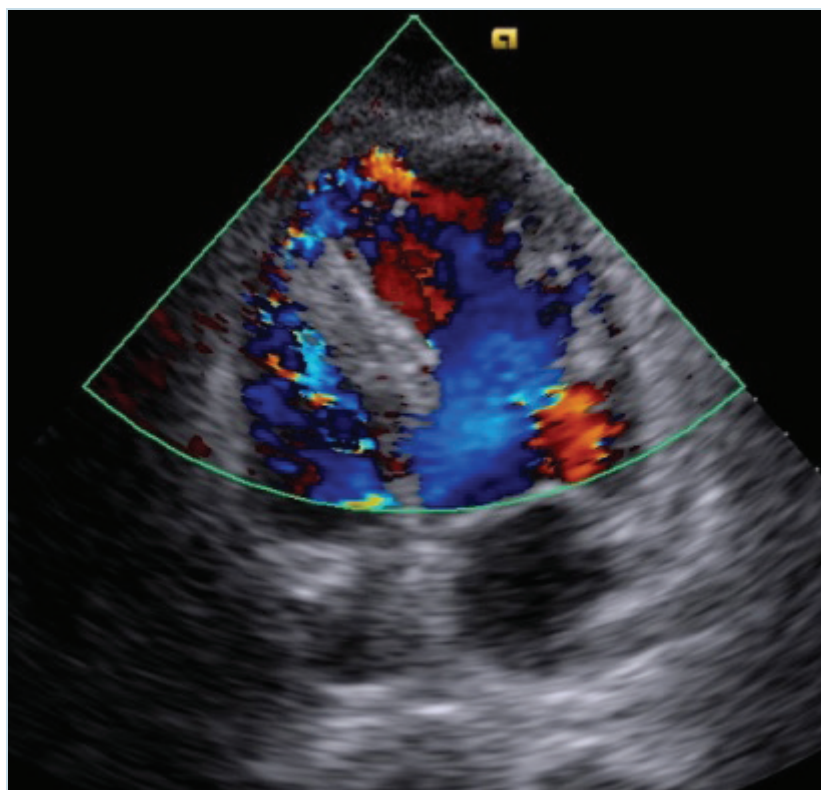

Figure 1

Transthoracic echocardiography with Doppler showing VSD after myocardial infarction due to anterior descending stenosis.

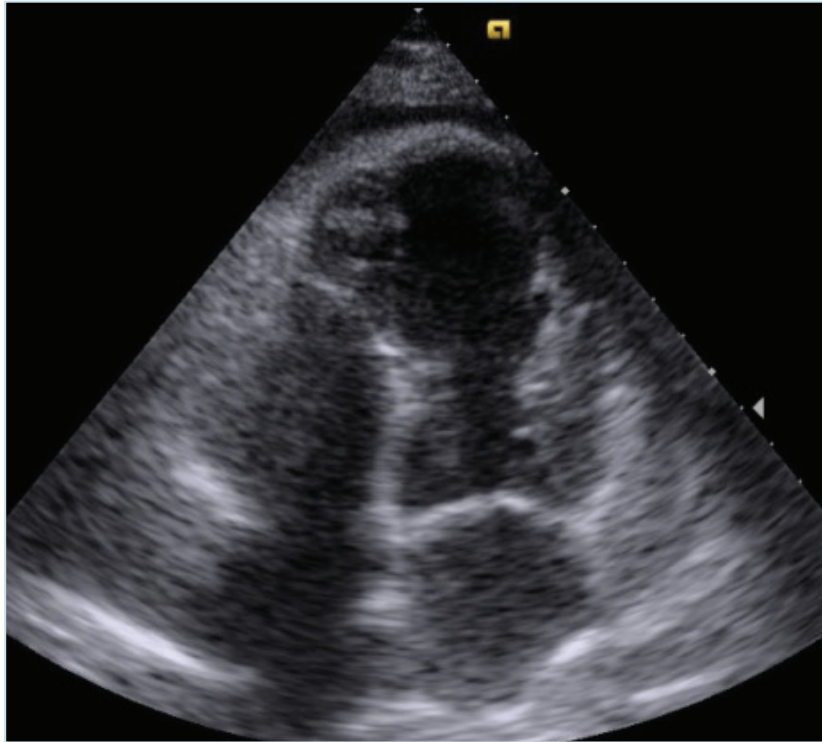

Figure 2

Transthoracic echocardiography before discharge.